

Mayo Nerve Block

Anatomy Review

Saphenous Nerve

1. Deep peroneal nerve
2. Branch of the medial dorsal cutaneous nerve
3. Branches of the medial plantar nerve
4. Saphenous Nerve



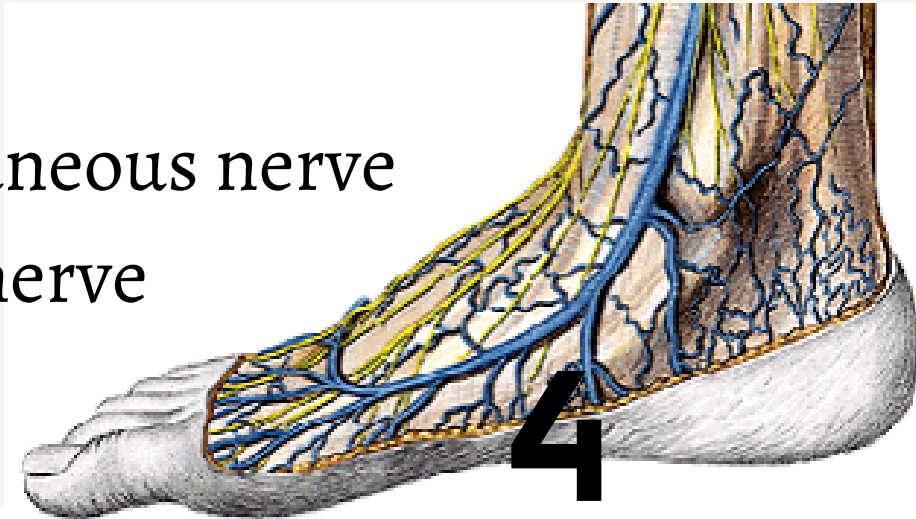

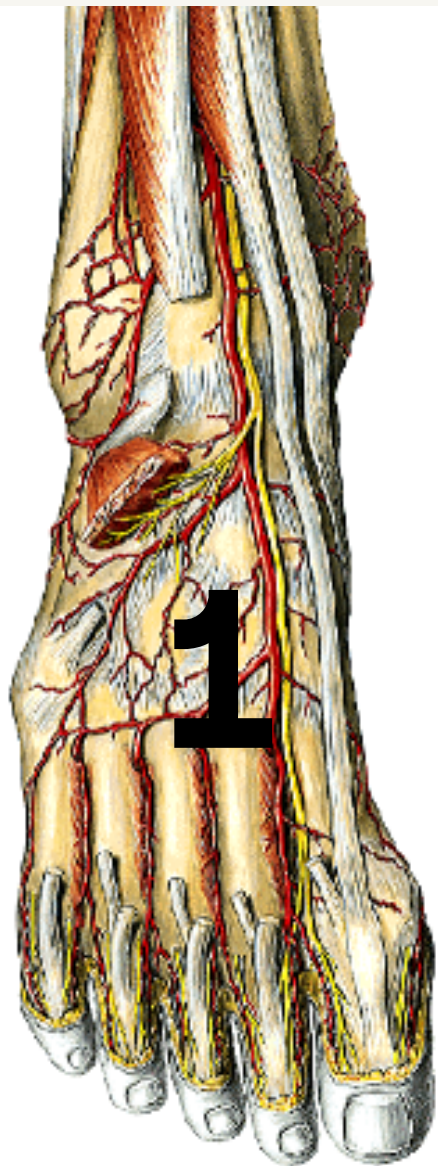

Deep peroneal nerve



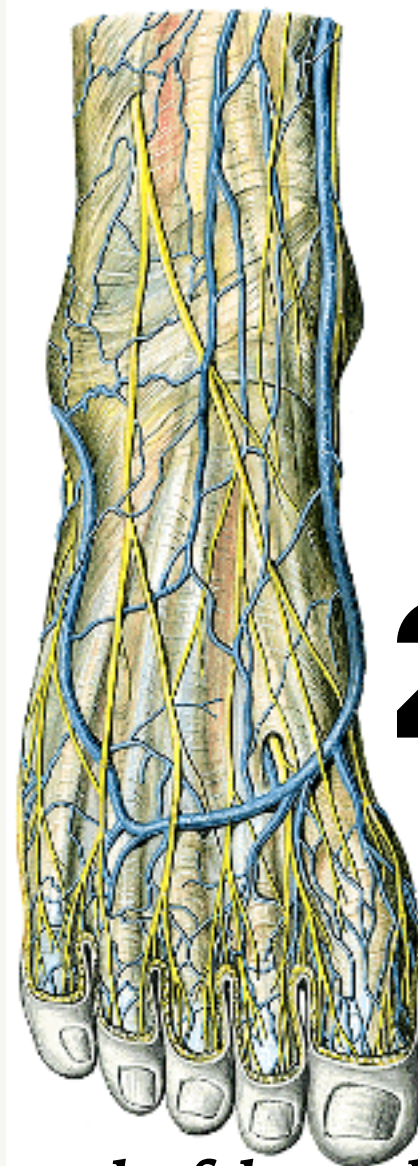

Branch of the medial dorsal cutaneous nerve



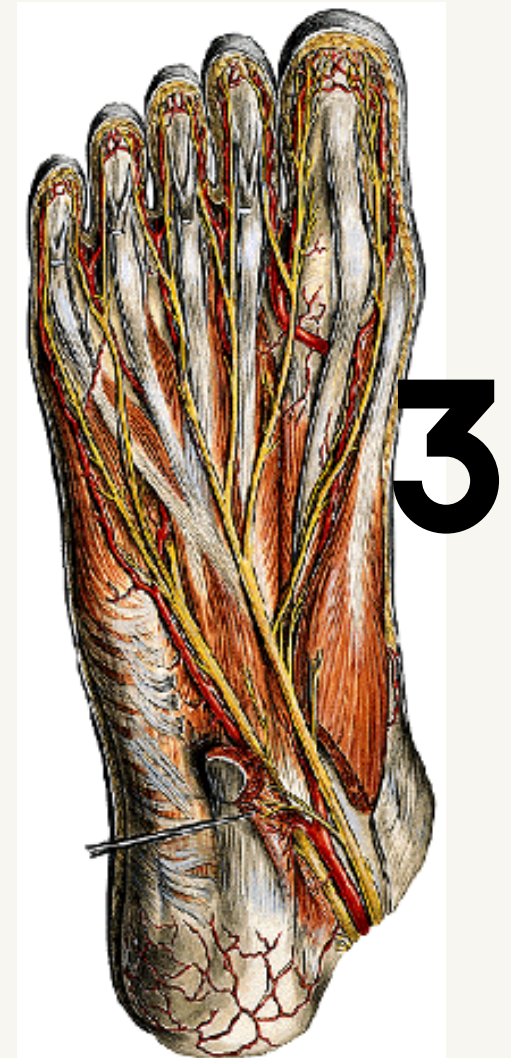

Branches of the medial plantar nerve