# Innervation of the Hallux

## Performing the hallux nerve block



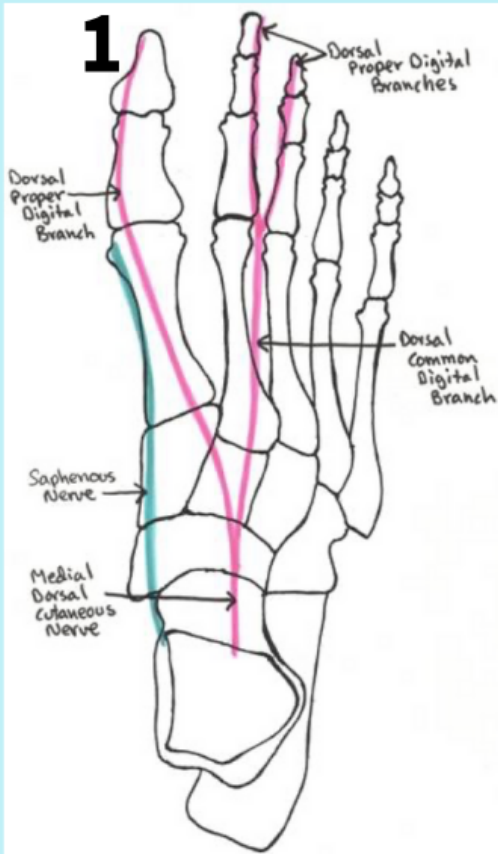

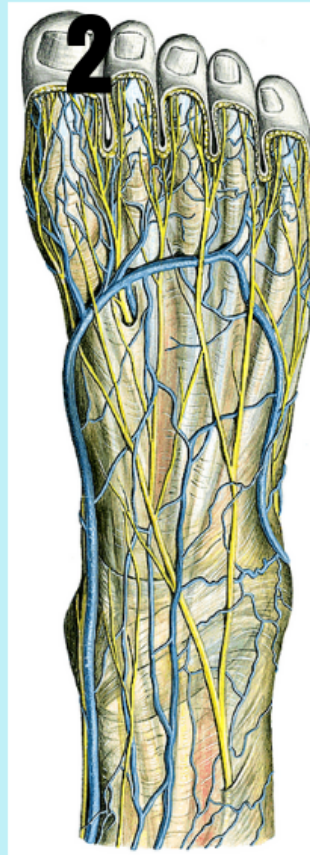

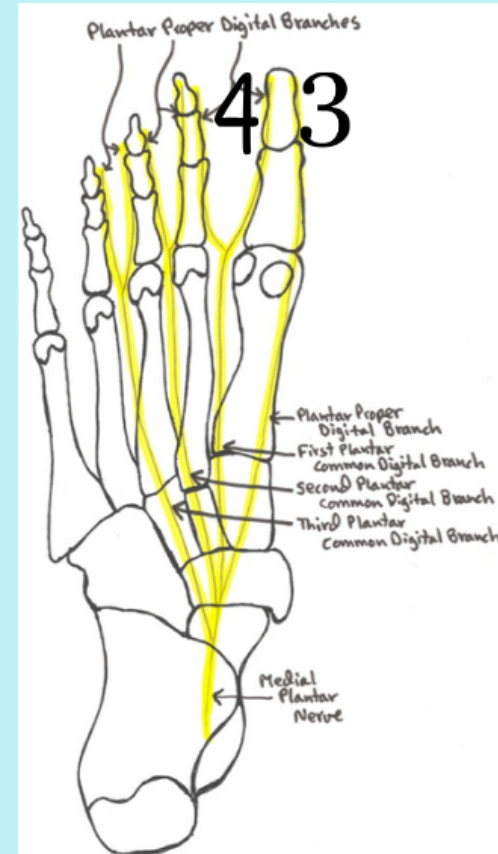

1. Dorsal proper digital branch of the medial dorsal cutaneous nerve - a branch of the **superficial peroneal nerve**
2. Dorsal digital nerve to the dorsal/lateral aspect of the hallux - a branch of the **deep peroneal nerve**
3. Plantar proper digital branch of the **medial plantar nerve**
4. Plantar proper digital branch of the first plantar common digital branch of the **medial plantar nerve**